



Lateral pterygoid M.

Medial pterygoid M.

Buccal branch

Mandibular trunk

Auriculotemporal N.

Inferior olveolar N.

Lingual N.







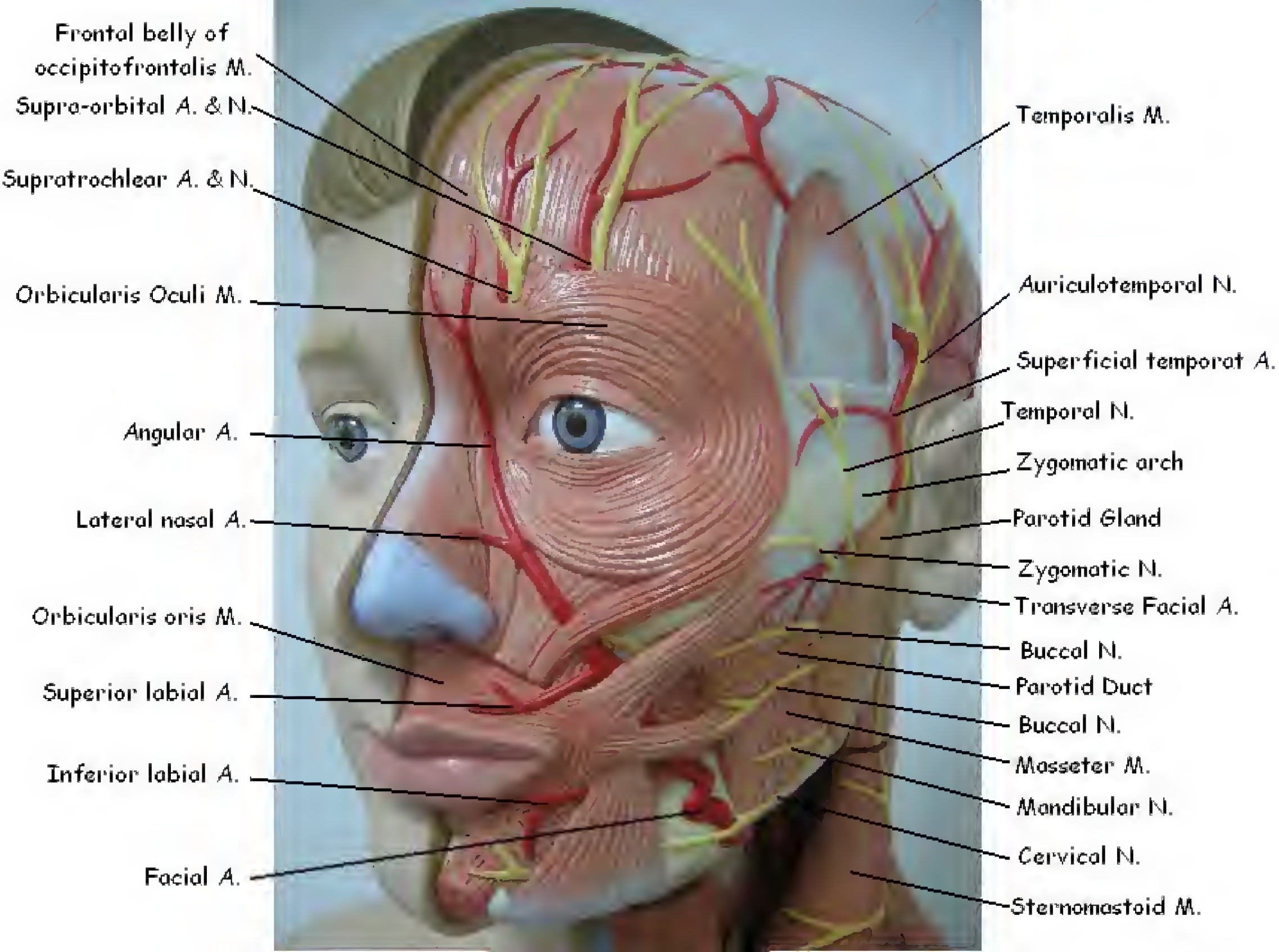

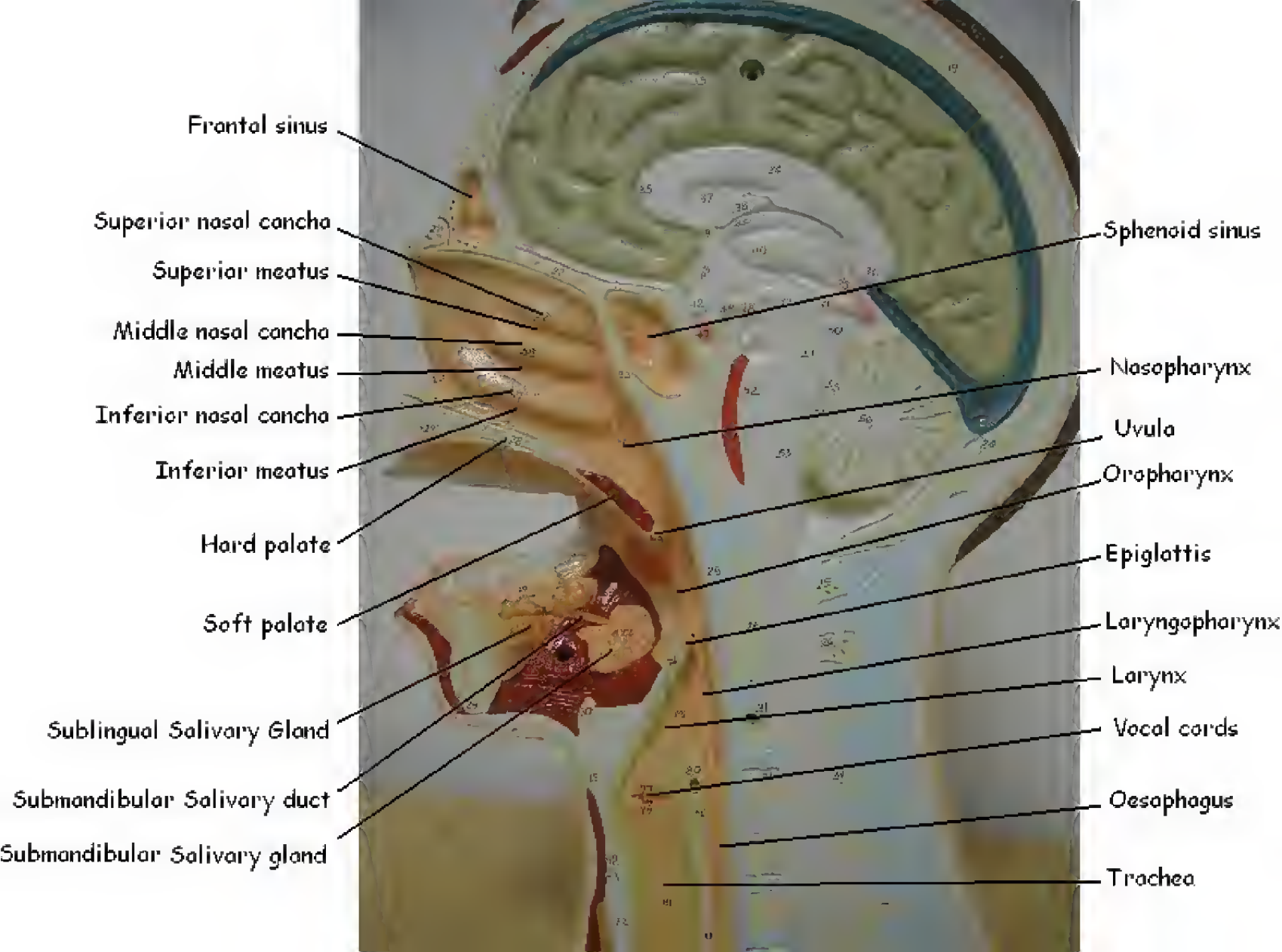

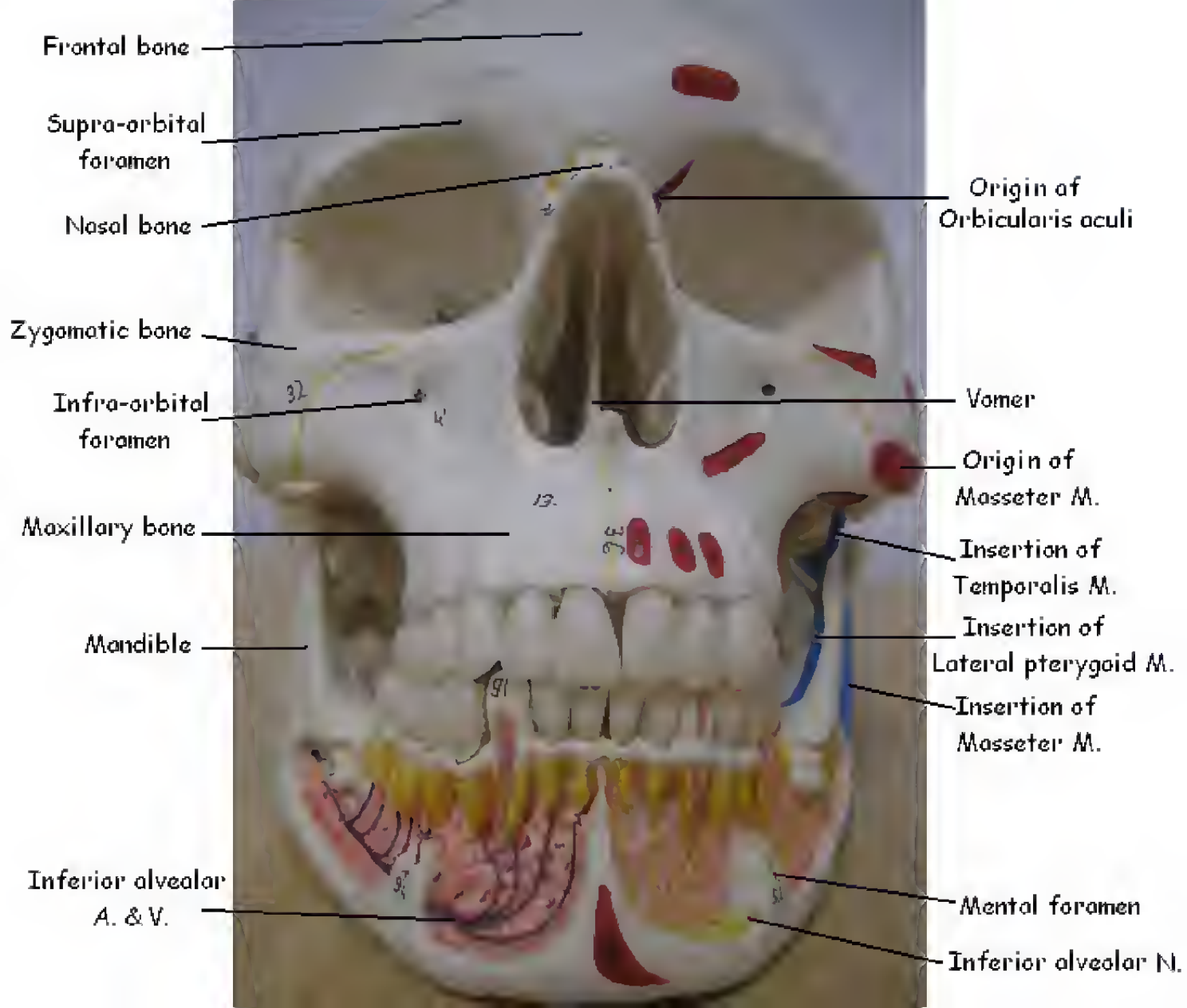

Frontal bone

Supra-orbital foramen

Nasal bone

Origin of Orbicularis oculi

Zygomatic bone

Infra-orbital foramen

Vomer

Origin of Masseter M.

Maxillary bone

Insertion of Temporalis M.

Mandible

Insertion of Lateral pterygoid M.

Insertion of Masseter M.

Inferior alveolar A. & V.

Mental foramen

Inferior alveolar N.















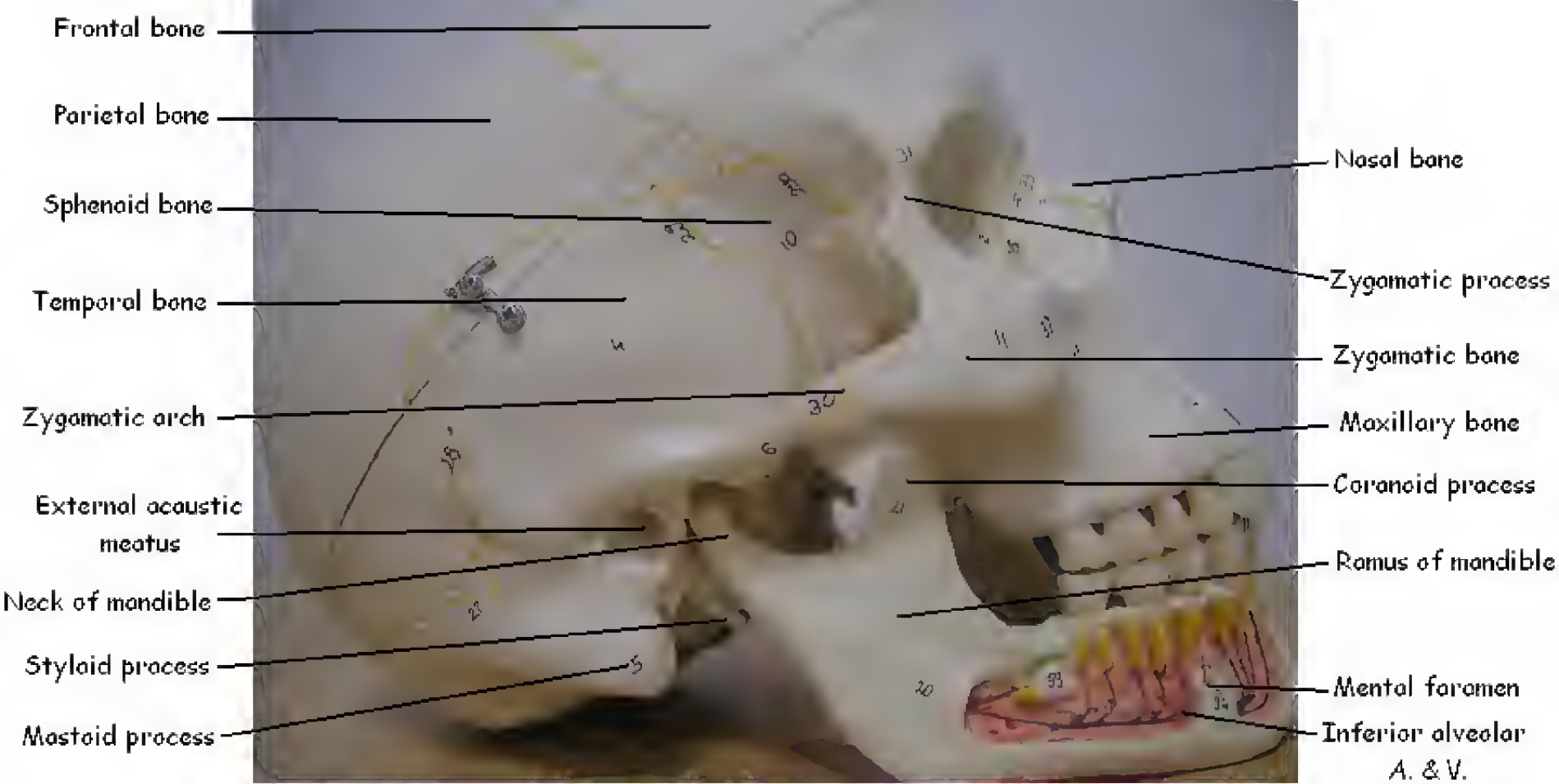

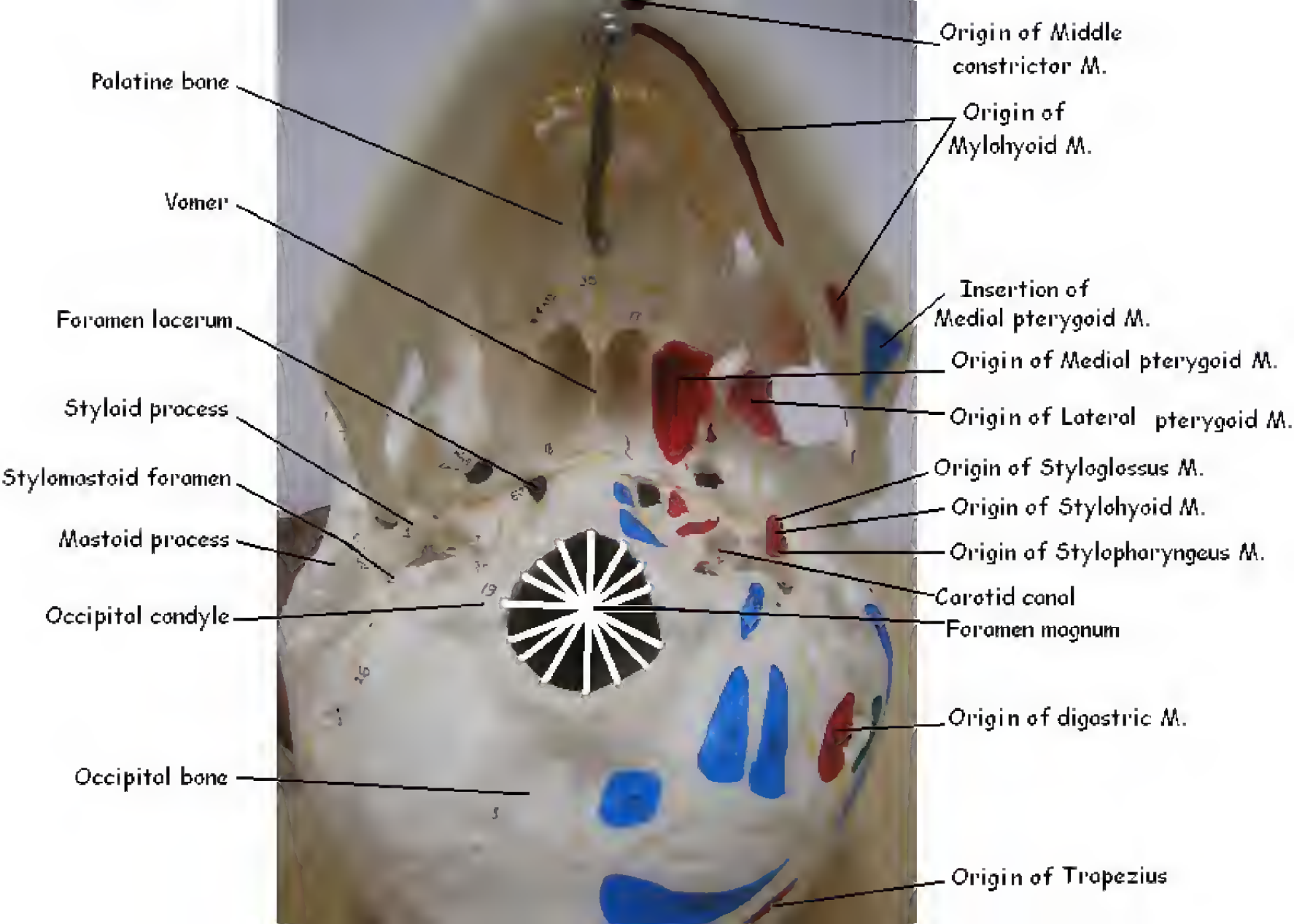

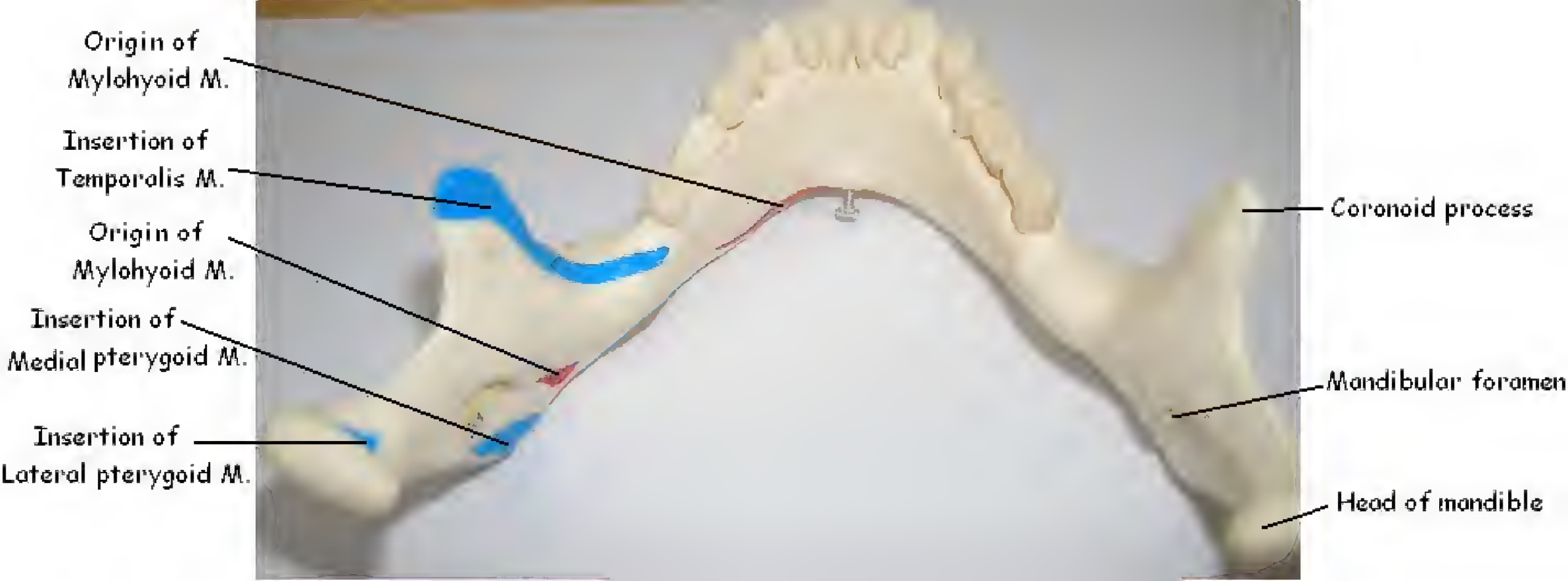

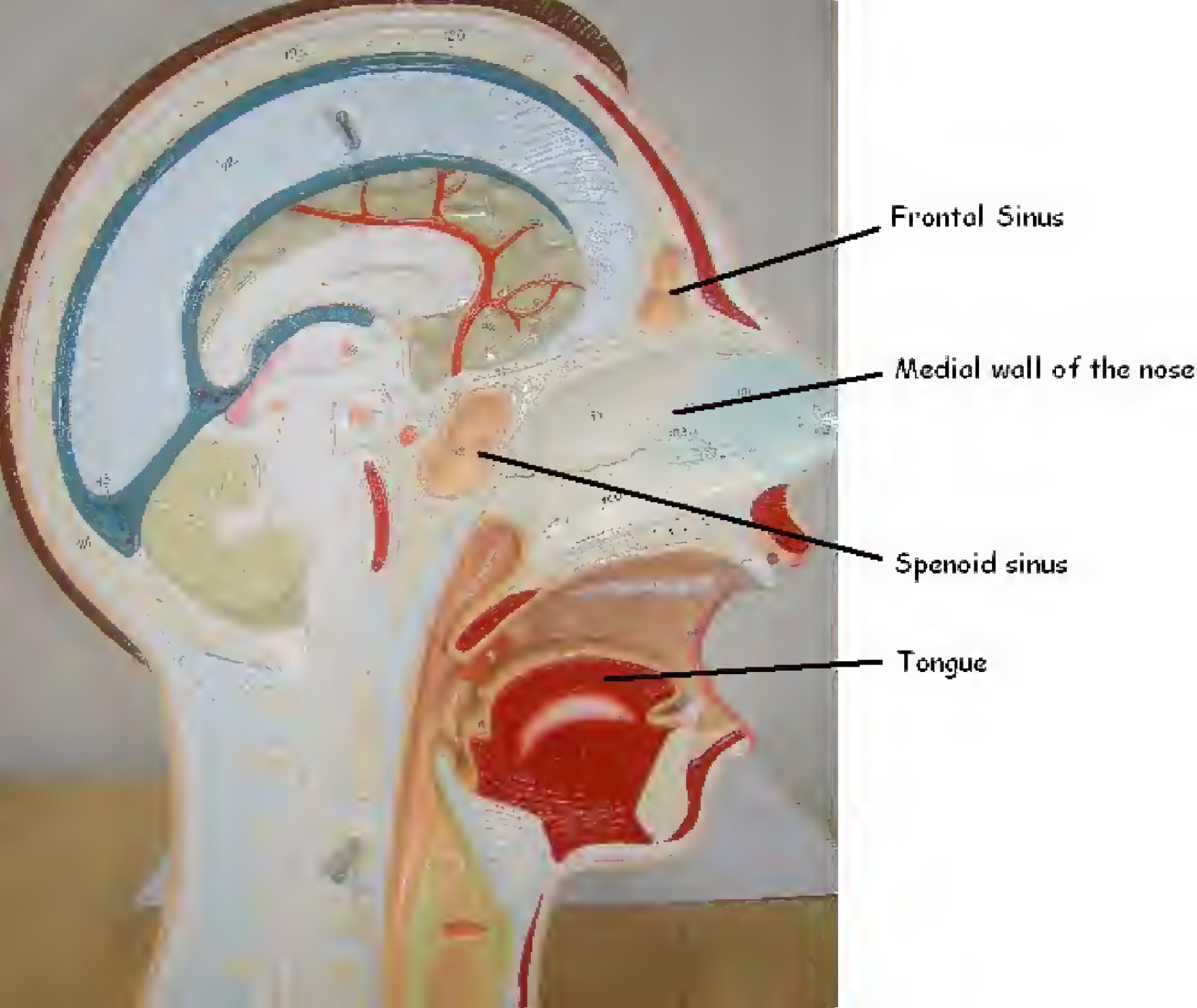

Maxillary A.

Temporalis

Superficial temporal A.

Superior labial A.

Buccinator M.

Inferior labial A.

Internal jugular V.

Facial A.

Internal carotid A.

External carotid A.

